

Available online at [www.sciencedirect.com](http://www.sciencedirect.com)

ScienceDirect

journal homepage: <http://www.elsevier.com/locate/pjnns>

## Case report

# Solitary fibrous tumour with intramedullary component: Case report and review of the literature

Thomas Robert <sup>a,\*</sup>, Christophe Duc <sup>b</sup>, Diego San Millán Ruíz <sup>c</sup>, Marc Morard <sup>a</sup>

<sup>a</sup> Department of Neurosurgery, Hôpital de Sion, Réseau Santé Valais, Sion, Switzerland

<sup>b</sup> Department of Pathology, Institut Central des Hôpitaux Valaisans, Sion, Switzerland

<sup>c</sup> Department of Radiology, Hôpital de Sion, Réseau Santé Valais, Sion, Switzerland

## ARTICLE INFO

## Article history:

Received 2 July 2013

Accepted 2 September 2013

Available online 23 January 2014

## Keywords:

Solitary fibrous tumour

Intramedullary spinal cord tumour

Medullary tumour imaging

CD34

Bcl2

## ABSTRACT

Solitary fibrous tumours (SFTs) are rare WHO grade I mesenchymal neoplasms that were first described in the visceral pleura. A wide variety of locations of SFT have been reported but only twelve cases of intramedullary solitary fibrous tumour. We report a case of thoracic spinal cord SFT.

A 49-year-old woman presented with clinical signs of dorsal myelopathy. Magnetic resonance imaging revealed an intradural mass at level T9–T10 which showed imaging features consistent both for an intra- and an extramedullary location of a solid tumour. Imaging findings were confirmed during surgery which was successful in resecting the extramedullary component. The intramedullary component could only be partially resected.

Solitary fibrous tumour is a rare pathological entity in the central nervous system. The course of intramedullary SFT is unknown and careful long-term follow-up is recommended.

© 2014 Polish Neurological Society. Published by Elsevier Urban & Partner Sp. z o.o. All rights reserved.

## 1. Introduction

Solitary fibrous tumour (SFT) is a rare neoplasm of mesenchymal origin that arise most commonly in the visceral pleura [1]. Solitary fibrous tumour can occur in a variety of other sites [2–5], including the central nervous system (CNS). Solitary fibrous tumours in CNS are usually dural based, meningioma-like masses [6–8]. Only few isolated cases of intramedullary SFT are described in the literature [9–17]. We report a case of intramedullary SFT with extramedullary component and review the literature.

## 2. Case report

A 49-year-old Caucasian woman presented for over one-year history of bilateral lower extremities numbness and paresthesia predominately on the right side associated with progressive inability to walk. She also described nocturnal back pain which forced her to stand up. General physical examination was normal. Neurological examination revealed decreased pain, light touch and joint position sensations below the T12 level. The legs were severely spastic, rendering the walk difficult. Increased deep tendon reflexes were demonstrated

\* Corresponding author.

E-mail address: [Thomas.robert43@gmail.com](mailto:Thomas.robert43@gmail.com) (T. Robert).

bilaterally in knees and ankles. There were no subjective or objective sphincter disturbances.

Magnetic resonance imaging (MRI) revealed an intradural mass measuring 13 mm longitudinally at the level T9-T10 (Fig. 1). The cranial component of the tumour seemed to be intramedullary and involved the posterior horns bilaterally. The caudal part was extramedullary and bulged posteriorly. There was no apparent infiltration of the dura mater or the posterior nerve roots. The mass was strongly hypointense to the spinal cord on spin-echo T2-weighted images and echo-gradient T2-weighted images with no blooming effect suggesting high

cellularity. The mass appeared mildly hypointense to the spinal cord on T1-weighted images with homogenous enhancement after gadolinium administration. The lesion was surrounded by intramedullary vasogenic oedema predominantly around the upper aspect of the tumour, extending over one vertebral level. No dural attachment and no "dural tail" were demonstrated on the gadolinium-enhanced studies.

Surgery was performed by a T9-T10 laminectomy approach. The tumour was definitely intramedullary in origin but was eccentric at the caudal aspect. The tumour appeared immediately, covered by an arachnoid layer. The tumour arose clearly



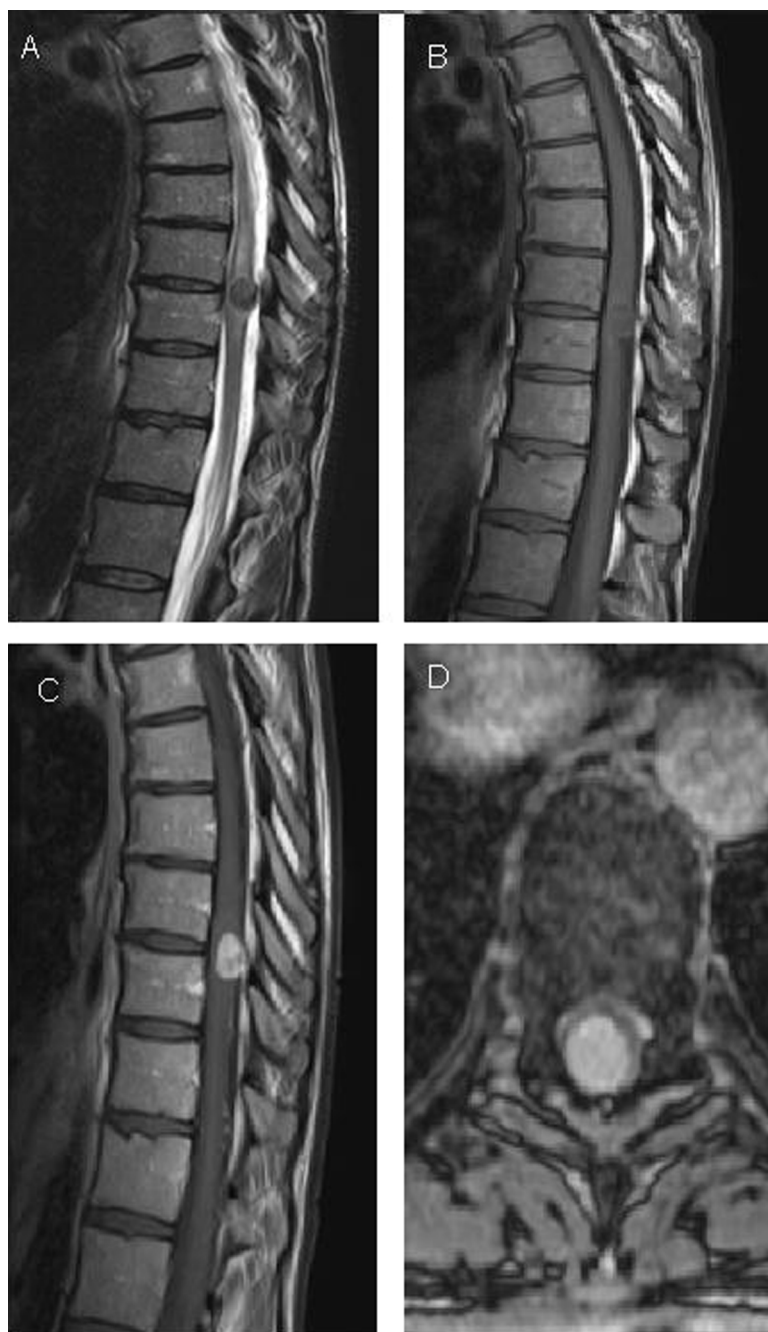

**Fig. 1 – (A) Sagittal T2-weighted magnetic resonance (MR) image demonstrates a low-intensity intramedullary tumour surrounded by oedema. (B) Sagittal T1-weighted MR image confirms the presence of isointense tumour. Post-gadolinium sagittal (C) and axial (D) MR images reveal homogeneous enhancement.**



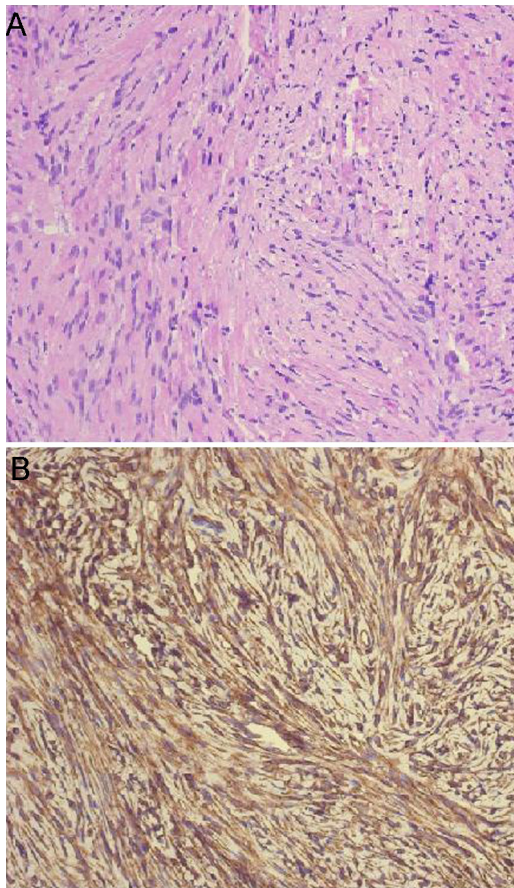

**Fig. 2** – Photomicrographs stained with HE showing a proliferation of predominantly spindle-shaped cells without atypia, mitoses and necroses (A). Immunohistochemical staining is positive for CD34 (B).

from inside the medulla which seemed to split in the midline. The cranial part of the tumour was imbedded in the medulla while the caudal part extruded and could appear as extramedullary. The tumour was very hard and ultrasonic aspirator could not aspirate it. We performed a piecemeal intracavitary excision. There was no cleavage plane between the tumour and the surrounded medulla. According to this, a complete excision of the tumour would have harboured a tremendous risk of neurological worsening and we decided to do a partial excision (Fig. 2).

The histological examination of the tumour demonstrated a solid proliferation of spindle-shaped cells with a patternless or fascicular growth pattern associated to a collagenous matrix background (Fig. 3). The immunohistochemical staining showed a strong and diffuse positivity for CD34 and Bcl-2. There was no mitosis and no necrosis. The proliferation index of the tumour, analysed with Mib-1 (Ki-67), was smaller than 1%. The tumour cells were negative for keratin, EMA, CD117, DOG1 and S-100 protein. The negativity for S-100 argued against nervous tumour such as schwannoma or neurofibroma; the negativity for EMA – against perineurinoma or meningioma. The overall morphology of the tumour was consistent with a SFT.

There was worsening of the joint position sense and the walk on the first postoperative week, but this had totally recovered in one month. Postoperative MRI demonstrated partial removal of the lesion with increased intramedullary oedema. It increased even if the patient has been operated.

Six months postoperatively, the neurological examination was normal and the patient was back to normal life and to work.

### 3. Discussion

Solitary fibrous tumour is a mesenchymal tumour that arises most commonly in the visceral pleura [1]. Histologically, the



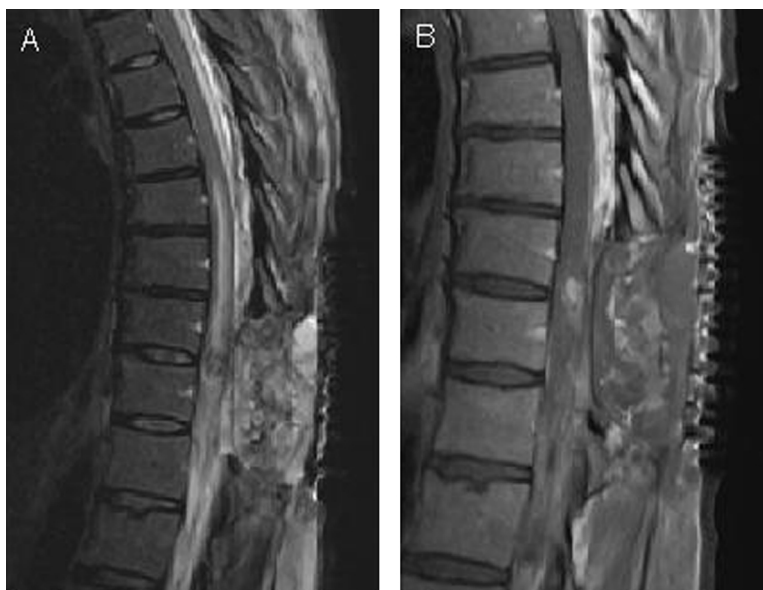

**Fig. 3** – Postoperative sagittal T2-weighted (A) and T1-weighted (B) MR images after partial removal of the lesion.

**Table 1 – Literature reports of intramedullary solitary fibrous tumour.**

Described by	Year	Age	Sex	Location	Signs	Aspect	Treatment	Clinical outcome	Recurrence	Follow-up
Carneiro et al. [9]	1996	50	M	Conus	Cono-caudal syndrome	Intra- and extramedullary	Total removal	Totally improved	Yes	5 years
Alston et al. [10]	1997	47	M	T4-T5	Brown-Sequard syndrome	Purely intramedullary	Total removal	Partially improved	No	2 months
Kanahara et al. [11]	1998	62	M	C6-C7	Cervical myelopathy	Dorsal portion, partially extramedullary	Total removal	ND	Not described	Not described
Mordani et al. [12]	2000	33	M	C5	Cervical myelopathy	Dorsal portion, predominantly intramedullary	Total removal	ND	No	18 months
Kawamura et al. [13]	2004	64	M	T2-T3	Brown Sequard syndrome	Right-sided, partially extramedullary	Partial removal	ND	No	6 months
Jallo et al. [14]	2005	59	M	T5	Dorsal myelopathy	ND	Total removal	ND	No	4.8 years
Jallo et al. [14]	2005	37	F	T2-T3	Paresthesias	ND	Total removal	ND	No	5 years
Jallo et al. [14]	2005	41	M	C6-C7	Cervical myelopathy	Eccentric, partially extramedullary	Total removal	ND	No	3.5 years
Jallo et al. [14]	2005	17	M	T5-T6	Scoliosis	Right-sided, partially extramedullary	Total removal	No neurological deficit	No	1.6 years
Ogungbo et al. [15]	2005	53	M	C3-C4	Cervical myelopathy	Two-thirds intramedullary	ND	Improvement in numbness and gait	ND	ND
Ishii et al. [16]	2009	63	F	C5	Paresthesias	Purely intramedullary	Total removal	Totally improved	No	14 months
Ciappetta et al. [17]	2010	75	F	T6-T7	Dorsal myelopathy	Right-sided, partially extramedullary	Total removal	Totally improved	No	24 months
Present case	2011	49	F	T9-T10	Dorsal myelopathy	Dorsal portion, partially extramedullary	Partial removal	Partially improved	No	6 months

ND – Not Described.

majority of SFT seems to be benign; however, SFT with atypical features has been described [5–8,18–21]. The completeness of resection and the histological appearance are the most important recognized prognostic factors [5–8]. Since the first case of pleural SFT described by Klemperer and Rabin [1] in 1931, a wide variety of extra-pleural locations of SFT such as liver [22], thyroid [23] and orbit [24] have been reported [25].

Solitary fibrous tumour of the CNS is included in the 2000 World Health Organization classification in the category of mesenchymal neoplasm [6]. SFT of the CNS is a distinct clinico-pathologic entity with similarities to fibrous meningioma and hemangiopericytoma [5,7]. The pathological diagnosis of SFT is a strong and diffuse positivity for CD34 and Bcl2 without any mitoses or necrosis. Differential diagnosis such as meningioma, schwannoma or neurofibroma is based on the negativity of the other immunohistochemical staining [26]. SFT of the CNS generally affects adults and tend to arise predominantly in the posterior fossa and the spinal column [6]. Five cases [5–7,18,21] of intraspinal and intracranial SFT with multiple locations have been described and Tachenouchi [18] reported a case of drop metastases after complete resection of a right fronto-parietal SFT.

Only few isolated cases [9–17] of intramedullary SFT are described in the literature (Table 1). First reported by Carneiro et al. in 1996, we reviewed 12 cases by a systematic analysis of Pubmed support. The median age at presentation is 50 years (range: 17–75 years) and sex ratio (M/F) is 2.25. The cervical (38%) and upper thoracic (46%) spine are the most frequent locations. Ninety-two percent (12/13) of the cases disclosed progressive neurologic deficits and 69% (9/13) presented an intradural extramedullary extension with dural-based attachment seen at surgery. In 76% (10/13), total resection could be accomplished with only one case of tumoural recurrence.

In studies about SFT of the CNS, these tumours seemed to be successfully managed by surgery alone [5–7,27–29]. Published data suggest that hypercellularity, marked nuclear atypia, high mitotic activity and a high proliferation index are risk factors for recurrence [1–4,30,31]. These findings were based on isolated cases of intramedullary SFT [9–17] as no case series are reported in the literature. Total removal of intramedullary SFT without worsening of neurological signs is, however, less easily achieved than in others locations. In the majority of reports of intramedullary SFT, the margins between the tumour and the spinal cord were not clear at surgery [10,12,13,16] as in our case where no cleavage plane existed between the cranial portion of the lesion and the spinal cord, precluding complete resection of the lesion. So, we would like to highlight that complete removal of intramedullary SFT could be technically difficult and could complicate the following management.

There are no clear data about the efficacy of adjuvant therapy (chemotherapy and radiotherapy) on recurrence, regrowth and progression of the lesion in case of intramedullary SFT [5–8]. The place of postoperative radiotherapy in partially resected or histologically atypical CNS SFTs is still unknown but is often chosen as analogous to the treatment of current meningeal tumours. Very few cases of SFT of the CNS treated by radiotherapy have been described [5–8] in the literature.

According to the literature, long follow-up is recommended after MRI due to the unpredictable behaviour of some SFT [1–8,25]. Few studies [5–9,18,21,32] reported recurrence of SFT of

the CNS several years after the first clinical manifestation. Magnetic resonance imaging of the neuraxis is recommended every year for the follow-up, although complete resection has been performed. The duration of follow-up is difficult to establish but we could propose a minimum of ten years regarding data about SFT in the CNS.

No data are available in the literature about management of recurrence or regrowth of the lesion. We think that the more appropriate is a second-look surgery without complement radiotherapy.

---

#### 4. Conclusion

Although SFTs are generally benign lesions, malignant cases of SFTs have been reported. In such cases, recurrence and metastasis may take place even after complete resection. Because of the rarity of reports and the lack of long-term follow-up, the course of intramedullary SFT is unknown and careful long-term follow-up is recommended. Magnetic resonance imaging of the neuraxis is the imaging of choice for the follow-up.

---

#### Conflict of interest

None declared.

---

#### Acknowledgement and financial support

None declared.

---

#### Ethics

The work described in this article has been carried out in accordance with The Code of Ethics of the World Medical Association (Declaration of Helsinki) for experiments involving humans; Uniform Requirements for manuscripts submitted to Biomedical journals.

---

#### REFERENCES

- [1] Klemperer P, Rabin CB. Primary neoplasms of the pleura. *Arch Pathol* 1931;11:385–412.
- [2] Bortolotti U, Calabro F, Loy M, Fasoli G, Altavilla G, Marchese D. Giant pericardial solitary fibrous tumor. *Ann Thorac Surg* 1992;54:1219–20.
- [3] El-Naggar AK, Ro JY, Ayala AG, Ward R, Ordonez NG. Localized fibrous tumor of the serosal cavities: immunohistochemical, electron-microscopic, and flow-cytometric DNS study. *Am J Clin Pathol* 1989;92:561–5.
- [4] Hanau CA, Miettinen M. Solitary fibrous tumor: histological and immunohistochemical spectrum of benign and malignant variants presenting at different sites. *Hum Pathol* 1995;26:440–9.
- [5] Vorster SJ, Prayson RA, Lee JH. Solitary fibrous tumor of the thoracic spine. *J Neurosurg (Spine 2)* 2000;92:217–20.
- [6] Metellus P, Bouvier C, Guyotat J, Fuentes S, Jouve A, Vasiljevic A, et al. Solitary fibrous tumors of the central

- nervous system: clinicopathological and therapeutic considerations of 18 cases. *Neurosurgery* 2007;60:715-21.
- [7] Johnson MD, Powell SZ, Boyer PJ. Dural lesions mimicking meningiomas. *Hum Pathol* 2002;33:1211-26.
- [8] Tihan T, Viglione M, Rosenblum MK, Olivi A, Burger PC. Solitary fibrous tumors in the central nervous system. *Arch Pathol Lab Med* 2003;127:432-9.
- [9] Carneiro SS, Scheithauser BW, Nascimento AG, Hirose T, Davis DH. Solitary fibrous tumor of the meninges: a lesion distinct from fibrous meningioma. *Am J Clin Pathol* 1996;106:217-24.
- [10] Alston SR, Francel PC, Jane JA. Solitary fibrous tumors of the spinal cord. *Am J Surg Pathol* 1997;21:477-83.
- [11] Kanahara T, Hirokawa M, Shimizu M. Solitary fibrous tumors of the spinal cord: report of a case with scrape cytology. *Acta Cytol* 1998;43:425-8.
- [12] Mordani JP, Haq IU, Singh J. Solitary fibrous tumors of the spinal cord. *Neuroradiology* 2005;42:679-81.
- [13] Kawamura M, Izawa K, Hosono N, Hirano H. Solitary fibrous tumors of the spinal cord: case report and review of the literature. *Neurosurgery* 2004;55:433-8.
- [14] Jallo GI, Roonprapunt C, Kothbauer K, Freed D, Allen J, Epstein F. Spinal solitary fibrous tumors: a series of four patients. *Neurosurgery* 2005;57:195-200.
- [15] Ogungbo B, Prakash S, Kulkarni G, Bradey N, Marks SM, Scoones D. Cervical intra-/extramedullary solitary fibrous tumor. *Br J Neurosurg* 2005;19:254-7.
- [16] Ishii K, Nakamura M, Masumoto M, Mukai M, Toyama Y, Chiba K. Intramedullary solitary fibrous tumor of the spinal cord. *J Orthop Sci* 2009;14:450-4.
- [17] Ciappetta P, D'Urso PI, Cimmino A. Intramedullary solitary fibrous tumors of dorsal spinal cord. *Neuropathology* 2010;30:273-8.
- [18] Tackenouchi T, Pannullo SC, Stieg PE. Solitary fibrous tumor with multiple intracranial and spinal lesions: case report. *Neurosurgery* 2001;68:1148-51.
- [19] Aftab S, Casey A, Tirabosco R. Fat-forming solitary fibrous tumor (lipomatous haemangiopericytoma) of the spine: case report and literature review. *Skeletal Radiol* 2001;39:1039-42.
- [20] Kakimaru H, Matsusaki M, Sanada H. Dumbbell-type spinal solitary fibrous tumor with paraplegia. *Orthopedics* 2009;32:213.
- [21] Munoz E, Prat A, Adamo B, Peralta S, Ramon y Cajal S, Valverde C. A rare case of malignant solitary fibrous tumor of the spinal cord. *Spine* 2008;33:397-9.
- [22] Kottke-Marchant K, Hart WR, Broughan T. Localized fibrous tumor of the liver. *Cancer* 1989;64:1096-102.
- [23] Cameselle-Teijeiro J. Solitary fibrous tumor of the thyroid. *Am J Clin Pathol* 1994;101:535-8.
- [24] Dorfman DM. Solitary fibrous tumor of the orbit. *Am J Surg Pathol* 1994;18:281-7.
- [25] Daigeler A, Lehnardt M, Langer S, Steinstrasser L, Steinau H, Mentzel T, et al. Clinicopathological findings in a case series of extrathoracic solitary fibrous tumors of soft tissues. *BMC Surg* 2006;6:10.
- [26] Chomik P, Michcik A, Michajłowski I. Solitary fibrous tumor in the oral cavity: a case report and diagnostic dilemma. *Postep Derm Alergol* 2012;29:395-400.
- [27] Ogawa T, Moriyama E, Beck H, Sonobe H. Solitary fibrous tumor of the thoracic spinal cord. *Neurol Med Chir (Tokyo)* 2005;45:371-5.
- [28] Malek AM, Weller SJ, Price DL, Madsen JR. Solitary fibrous tumor presenting as a symptomatic intraspinal mass: case report. *Neurosurgery* 1997;40:844-7.
- [29] Kurtkaya O, Elmaci I, Sav A, Pamir MN. Spinal solitary fibrous tumor: seventh reported case and review of the literature. *Spinal Cord* 2001;39:57-60.
- [30] Vassal F, Manet R, Forest F, Camdessanche JP, Peoch M, Nuti C. Solitary fibrous tumors of the central nervous system: report of five cases with clinicopathological and outcome patterns. *Acta Neurochir* 2008;153:377-84.
- [31] Caroli E, Salvati M, Orlando ER, Lenzi J, Santoro A, Giangaspero F. Solitary fibrous tumors of the meninges. *Neurosurg Rev* 2004;27:246-51.
- [32] Kataoka H, Akiyama Y, Kubo S, Itoh H, Hamasuna R, Tajima H, et al. Solitary fibrous tumors of the spinal nerve rootlet: case report and literature survey. *Pathol Int* 1999;49:826-30.